



http://jctm.mums.ac.ir

Chondroblastic Osteosarcoma of the Clavicle: A Case Report

Reza Bagheri¹, Maryam Saberi-Karimian^{1*}

¹ Lung Diseases Research Center, Mashhad University of Medical Sciences, Mashhad, Iran.

ARTICLEINFO

Article type: Images in Cardiothoracic Surgery

Article history: Received: 10 Oct 2020 Revised: 01 Jan 2021 Accepted: 14 September 2021

Keywords: Chondroblastic Osteosarcomas Clavicle

ABSTRACT

In current observational study, we have reported a patient with Iraqi nationality suffering from chondroblastic osteosarcoma of the clavicle (Figure 1). He aged 17 years old having height 1.75 m and weight 60 kg without any family history of malignancy. The signs have been started 1 year ago as a painful swelling. MRI showed a cortical expansion and bone destruction (Figure 2). Diagnosis was made based on fine needle aspiration (FNA) and biopsy. The patient underwent a chemotherapy course but did not respond to the treatment. After chemotherapy, he did not take any medicine and referred to the physician's office with swelling in right clavicule in 30th January, 2021. 3 months after the end of chemotherapy, the claviculectomy surgery was performed without reconstruction. He underwent the sub-total clavicular resection surgery at Razavi Hospital, Mashhad, Iran. Tumor swelling was 3 x 4 cm and the length of the excised clavicle was about 7 cm (Figure 3). Two months after the surgery, he was followed up and stated no issues. Figure 4 has shown light micrograph with a numerous fusiform osteoblastic cells.

► Saberi-Karimian, M., Bagheri, R. Chondroblastic Osteosarcoma of the Clavicle: A Case Report. J Cardiothorac Med. 2021; 9(3):867-868

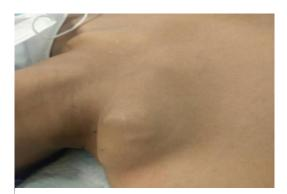

Figure 1: Chondroblastic osteosarcoma macroscopic view.

^{*}Corresponding author Maryam Saberi-Karimian, Lung Diseases Research Center, Mashhad University of Medical Sciences, Mashhad, Iran, 99199-91766, Tel: +985138412840, Fax: +985138412840, Email: saberikm@mums.ac.ir © 2016 mums.ac.ir All rights reserved.

This is an Open Access article distributed under the terms of the Creative Commons Attribution License (http://creativecommons.org/licenses/by/3.0), which permits unrestricted use, distribution, and reproduction in any medium, provided the original work is properly cited.

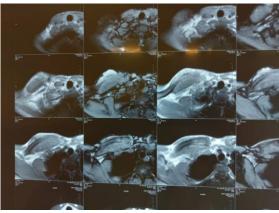

Figure 2: Magnetic resonance imaging (MRI) of chondroblastic osteosarcoma. A T1-weighted imaging of the right clavicle demonstrated a cortical expansion and bone destruction.

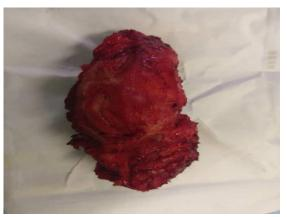

Figure 3: Chondroblastic osteosarcoma macroscopic sampling

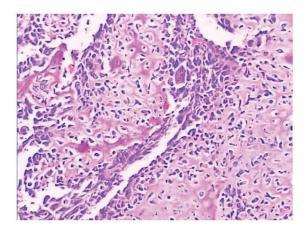

Figure 4: Chondroblastic osteosarcoma under microscopic field (H&E; 20x), (Zheng et al., 2015).

Conflicts of interest

The authors have declared no conflict of interest.