

## Unusual Presentation of Cervical Esophageal Foreign Body

Reza Bagheri<sup>1</sup>, Reza Afghani<sup>2\*</sup>

<sup>1</sup> Thoracic Surgeon, Cardio- Thoracic Surgery & Transplant Research Center, Emam Reza Hospital, Faculty of Medicine, Mashhad University of Medical Sciences, Mashhad, Iran

<sup>2</sup> Fellowship of Thoracic Surgery, Cardio- Thoracic Surgery & Transplant Research Center, Emam Reza Hospital, Faculty of Medicine, Mashhad University of Medical Sciences, Mashhad, Iran

### ARTICLE INFO

Article type:

Image in Cardio-Thoracic Medicine

Article history:

Received: 24 Feb 2014

Revised: 20 Mar 2014

Accepted: 13 Apr 2014

Keywords:

Esophageal

Foreign Body

Esophagoscopy

### ABSTRACT

A 42-year-old woman was admitted to the hospital because of odynophagia and neck pain after swallowing a piece of bone. Anteroposterior (AP) and lateral neck X-ray showed the foreign body. Rigid esophagoscopy under general anesthesia was performed and foreign body extracted by rigid esophagoscopy.

► Please cite this paper as:

Bagheri R, Afghani R. Unusual Presentation of Cervical Esophageal Foreign Body. J Cardiothorac Med. 2014; 2(2): 176.



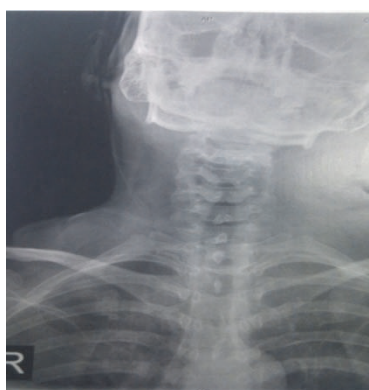

Figure 1. AP chest and neck X-ray of the patient



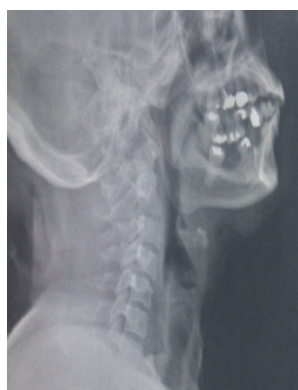

Figure 2. Lateral neck X-ray of the patient



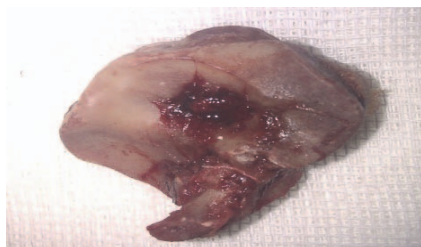

Figure 3. Picture of the foreign body (bone) after extracting by rigid esophagoscopy



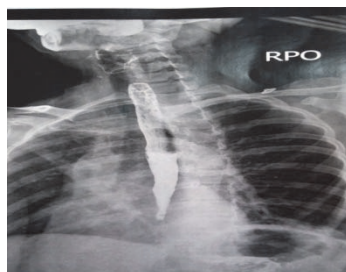

Figure 4. Barium swallow 2 days after removal of foreign body

\*Corresponding author: Reza Afghani, Cardio- Thoracic Surgery & Transplant Research Center, Emam Reza Hospital, Faculty of Medicine, Mashhad University of Medical Sciences, Mashhad, Iran. Tel: 0511-8594083; Fax: 0511-8436199; E-mail: Afghanir@mums.ac.ir

© 2014 mums.ac.ir All rights reserved.

This is an Open Access article distributed under the terms of the Creative Commons Attribution License (<http://creativecommons.org/licenses/by/3.0>), which permits unrestricted use, distribution, and reproduction in any medium, provided the original work is properly cited.