

Multinodular goiter hot nodule with amazing shape of thyroid

Reza Bagheri^{1*}

¹ Thoracic Surgeon, Lung Diseases Research Center, Mashhad University of Medical Sciences, Mashhad, Iran.

ARTICLE INFO

Article type:
Images in Cardiothoracic Surgery

Article history:
Received: 26 Dec 2019
Revised: 01 Jan 2020
Accepted: 20 Feb 2020

Keywords:
Multinodular Goiter
Hot Nodule
Diagnosis

ABSTRACT

A 45-year-old female presented with symptoms of hyperthyroidism and hot nodules in the right lobe, which was diagnosed as nodular goiter by fine-needle aspiration. An anomalous thyroidectomy and difficult dissection with multiple rotations were performed around the trachea. As a remark, the pathology confirmed the presence of goiter with modular nodules (Figure 1). A macroscopic photograph showing the thyroid.

► Please cite this paper as:

Bagheri R. Multinodular goiter hot nodule with amazing shape of thyroid, *J Cardiothoracic Med.* 2020; 8(1):588-588



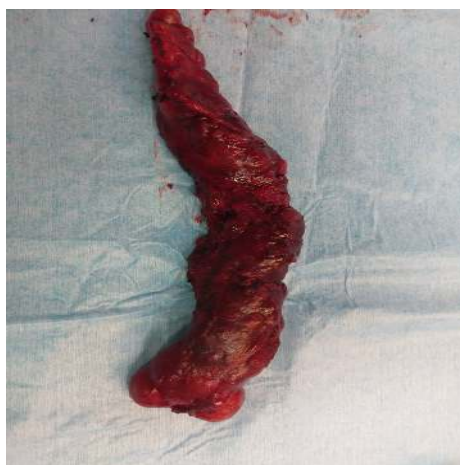

Figure 1: A macroscopic photograph showing of thyroid.

*Corresponding author: Corresponding author: Reza Bagheri, Lung Diseases Research Center, School of Medicine, Mashhad University of Medical Sciences, Mashhad, Iran. Tel and Fax: +985138402972; Email: Bagherir@mums.ac.ir
© 2016 mums.ac.ir All rights reserved.

This is an Open Access article distributed under the terms of the Creative Commons Attribution License (<http://creativecommons.org/licenses/by/3.0>), which permits unrestricted use, distribution, and reproduction in any medium, provided the original work is properly cited.